

---

## IMAGES IN CLINICAL MEDICINE



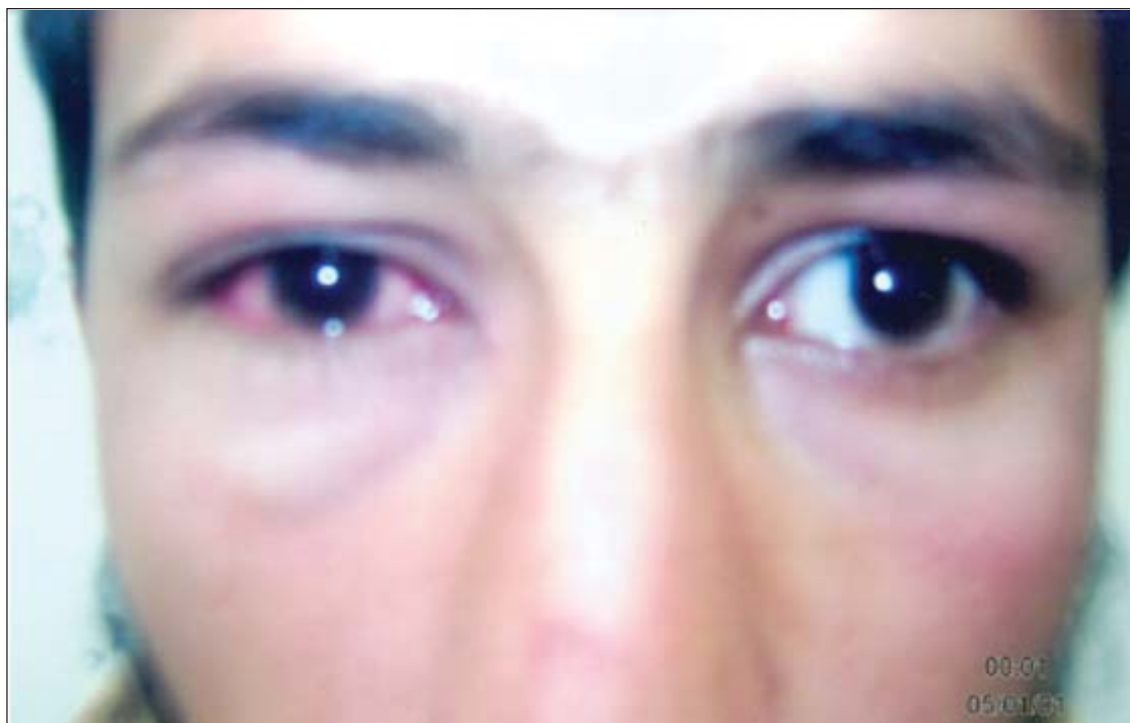

### ACUTE CONJUNCTIVITIS

Infective conjunctivitis usually starts unilaterally which may later become bilateral. This young man presented with infection in his left eye a week ago that cleared with treatment. Infection has now appeared in his right eye. A typical presentation of this condition.

#### Iftikhar Ahmad

Assistant Professor  
Department of Community Medicine  
Gomal Medical College  
D.I.Khan, Pakistan